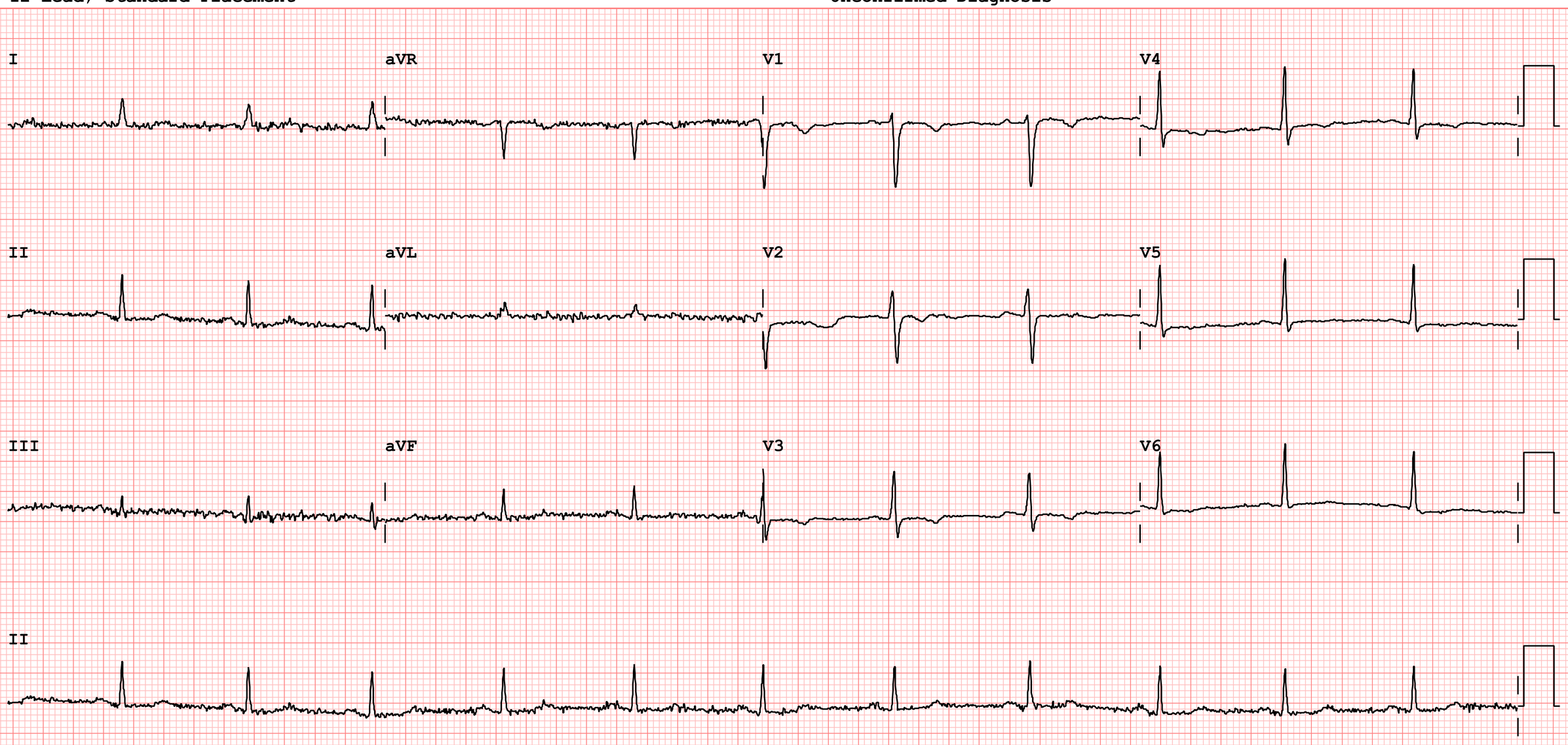
SINGAM MAMATHA 31/07/2021 17:58:58

25 Years Female SRINIVASA HEART CENTRE,HNK,WGL.

Rate	70	. SINUS RHYTHM.....normal P axis, V-rate 50- 99
RR	857	. BORDERLINE ABNRM T, ANTEROLATERAL LEADS.....T flat/neg, I aVL V2-V6
PR	150	. PROLONGED QT INTERVAL.....QTc >495mS
QRSD	102	. BASELINE WANDER IN LEAD(S) V6
QT	572	
QTcB	618	
QTcF	602	
--AXIS--		
P	84	
QRS	33	
T	48	

- ABNORMAL ECG -

12 Lead; Standard Placement Unconfirmed Diagnosis



Device: Speed: 25 mm/sec Limb: 10 mm/mV Chest: 10.0 mm/mV F 60~ 0.15-150 Hz 100B CL P?